EEG



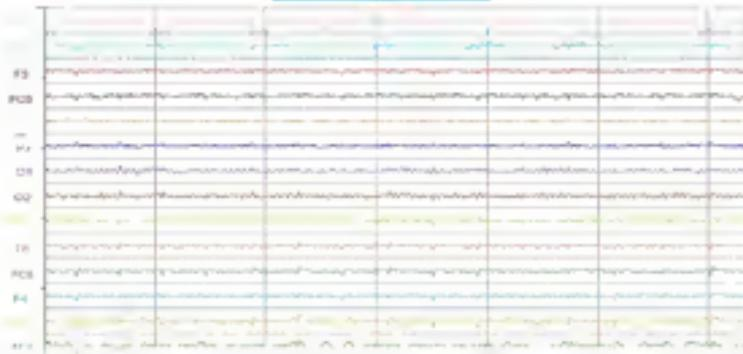

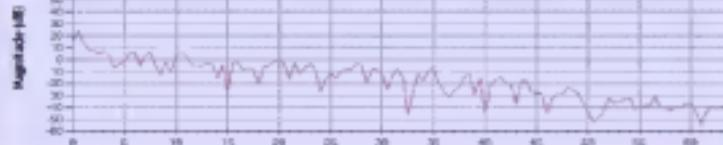

Level IV  
electroencephalography  
Reduced alpha waves  
Occasional occurrence of waves  
low frequency slow

Mapa Conceptual Copyright  
Foundation's Mas i Manjon

<2009>

<http://www.fundacion-dr-yoshi-eras.org>

Dr. J. Mas i Manjon

